



TOP 10



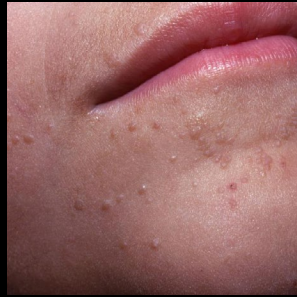

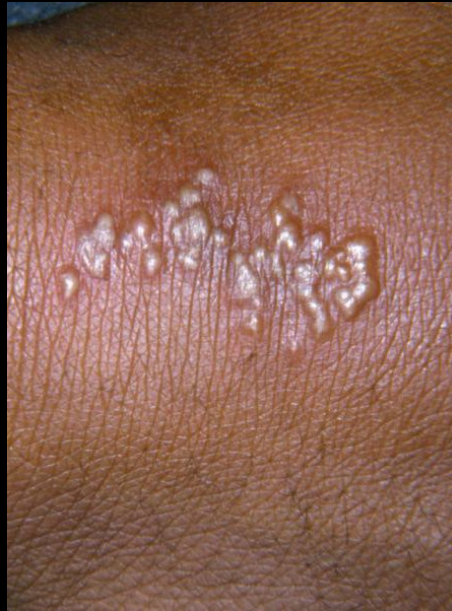

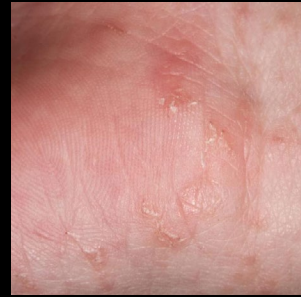

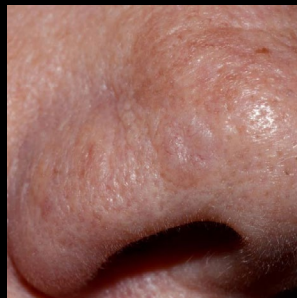

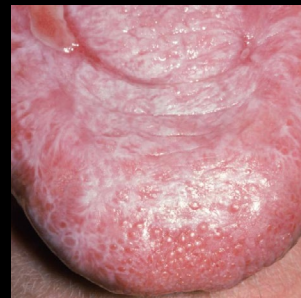

Missed Dermatologic
Diagnoses in Primary Care

Diagnosis 1



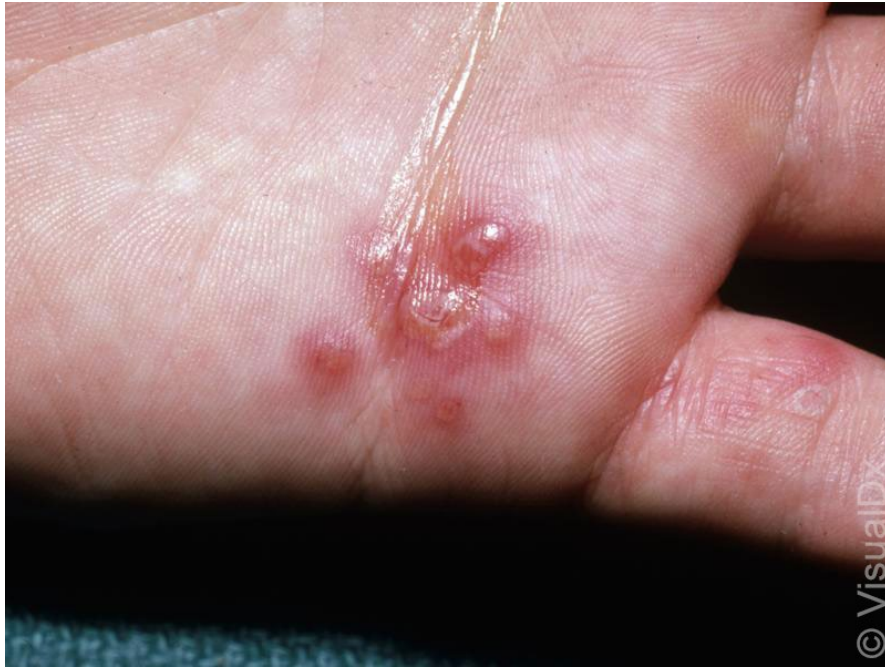

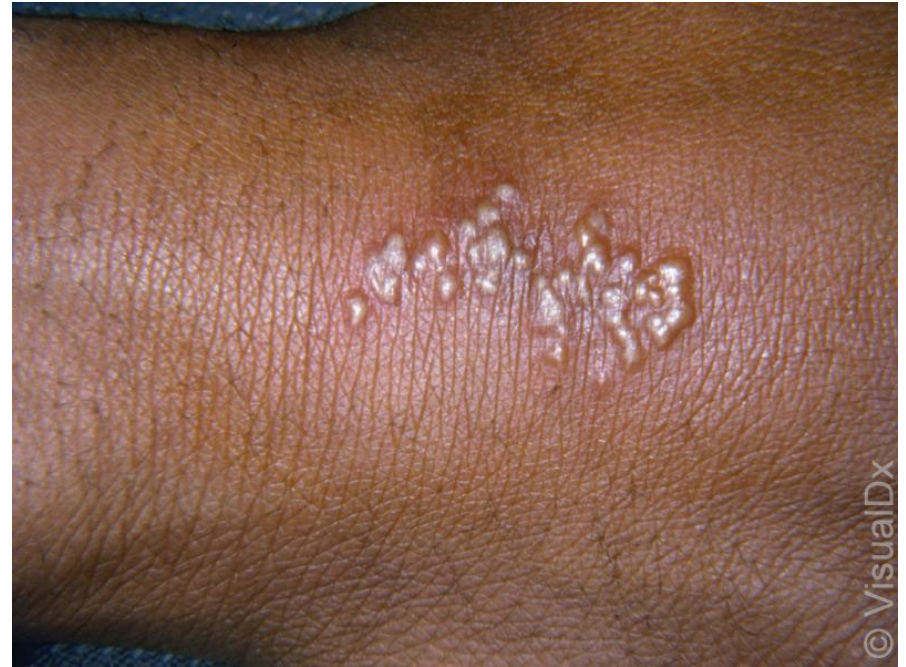

Answer on next slide.

Diagnosis 1



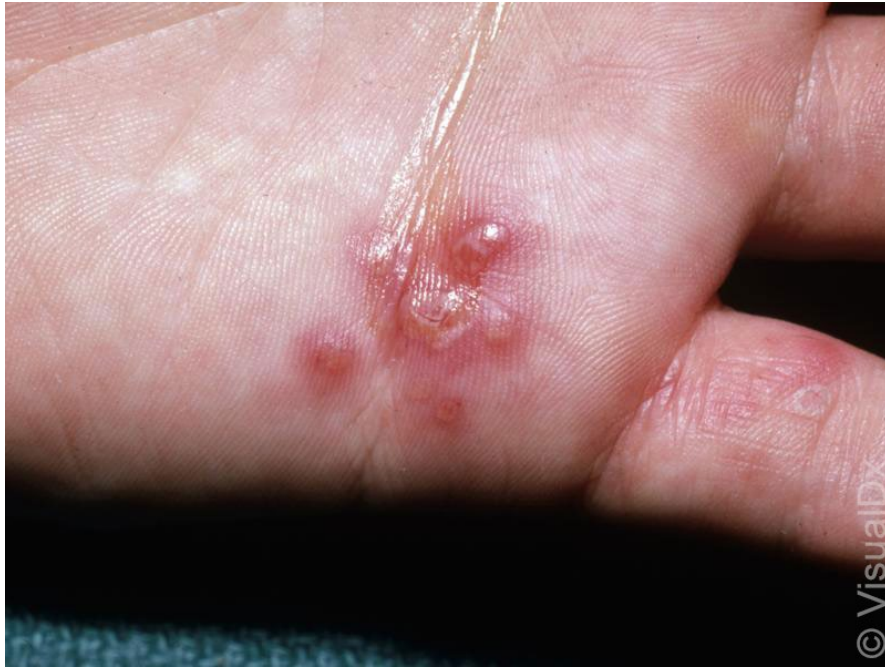

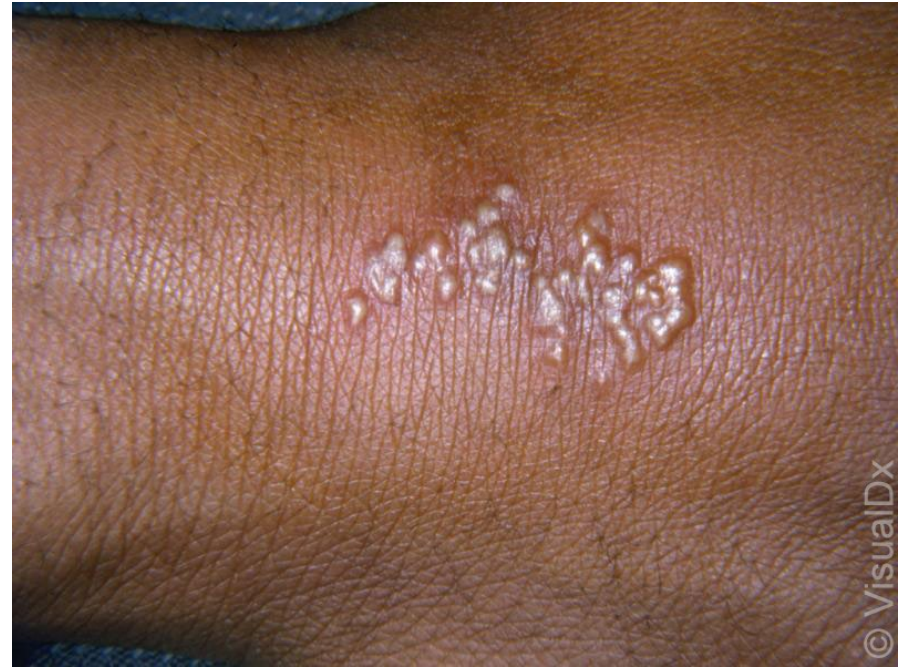

Herpes simplex virus

Variant locations such as the palm may be missed.

[Click to see clinical information and images.](#)

Diagnosis 2



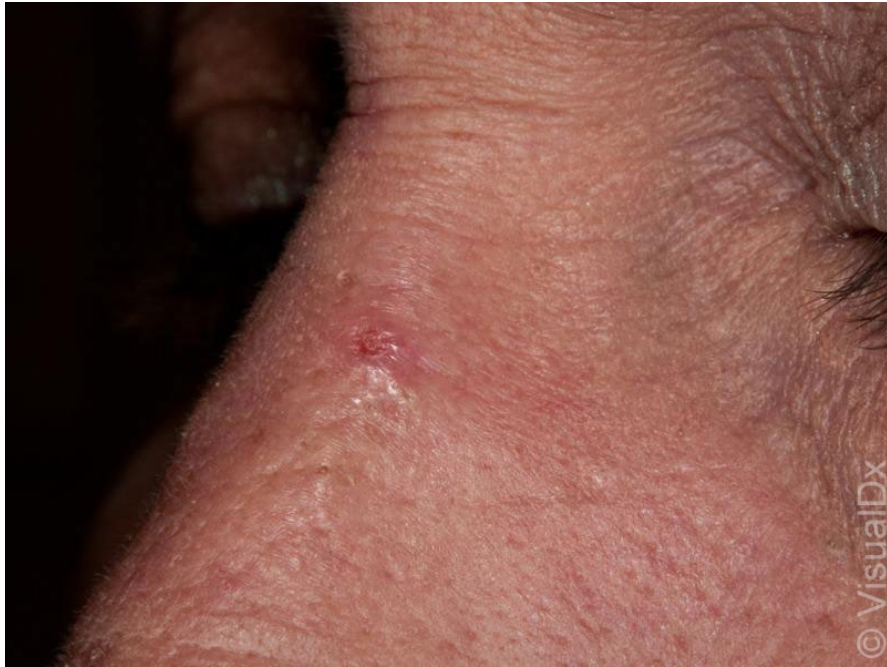

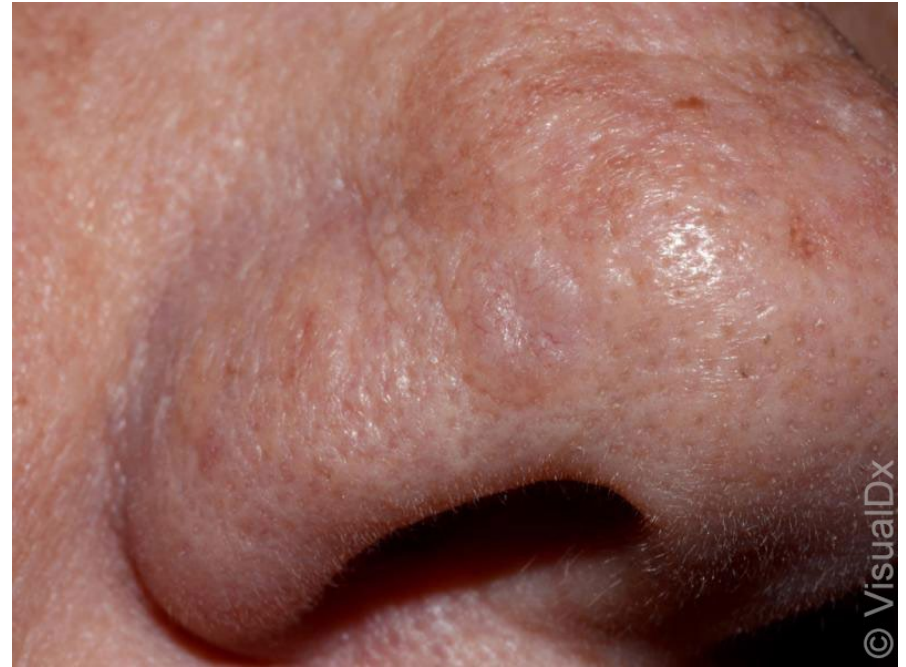

Answer on next slide.

Diagnosis 2



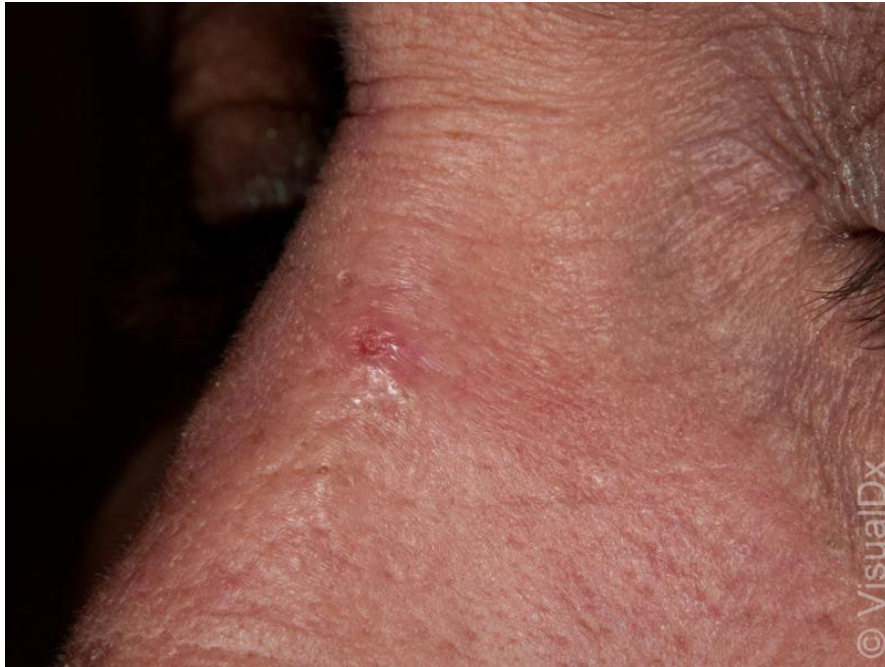

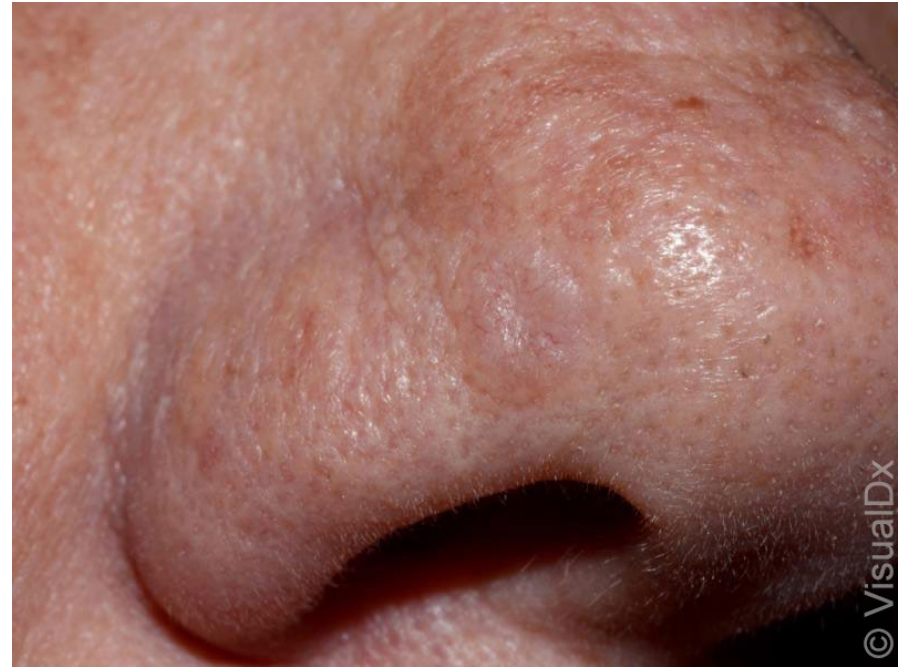

Basal cell carcinoma

Small early lesions are often missed.

[Click to see clinical information and images.](#)

Diagnosis 3



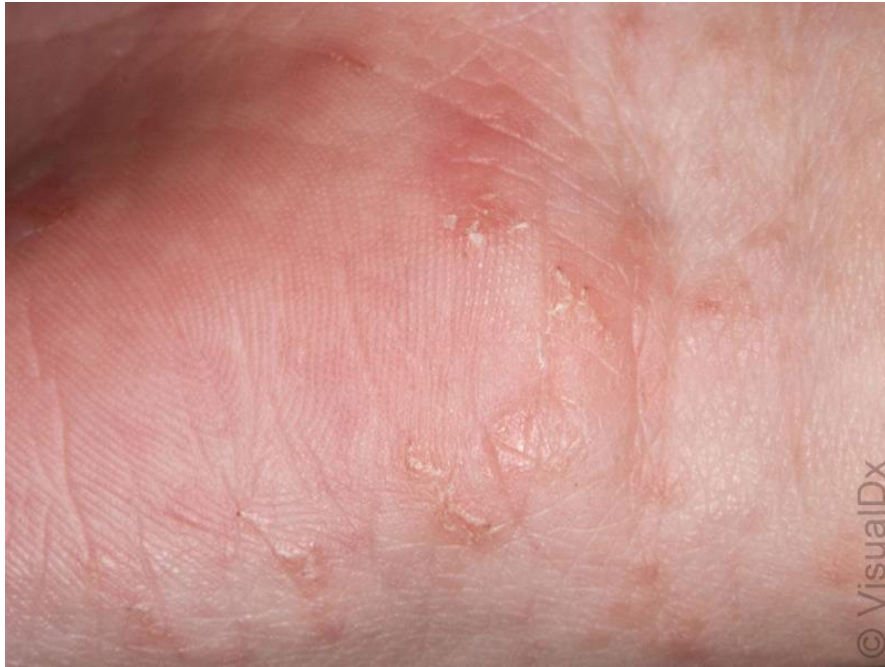

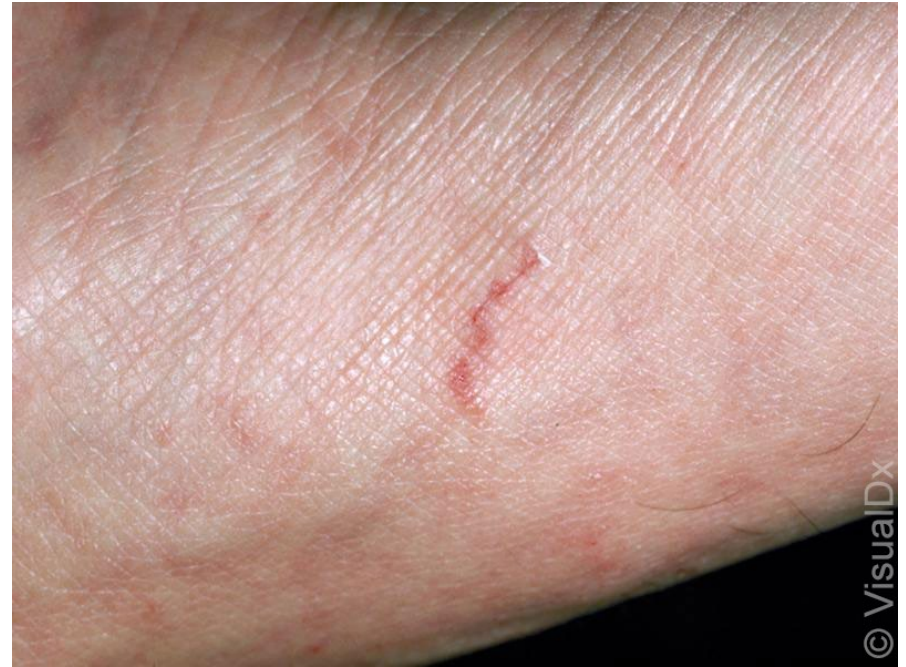

Answer on next slide.

Diagnosis 3



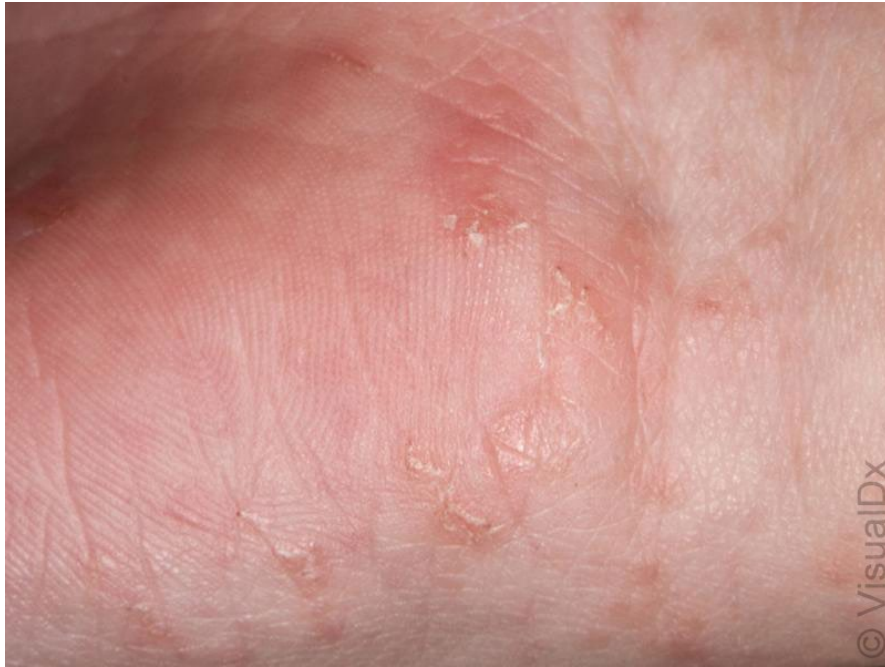

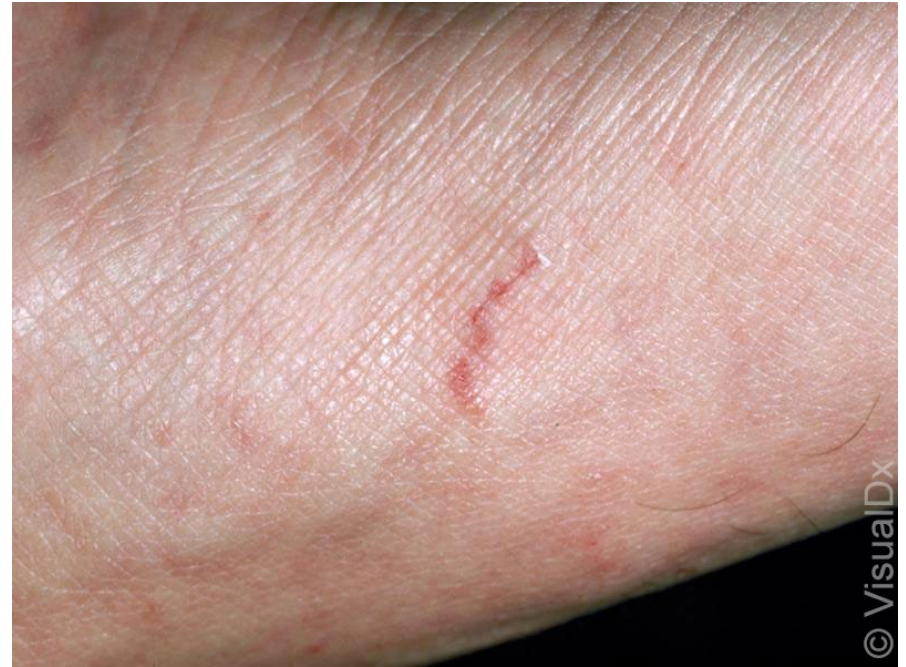

Scabies

Scabies burrows frequently are seen at the palm and wrist and might not be present in the webspaces.

[Click to see clinical information and images.](#)

For the rest of this **Top 10 Image Challenge**, as well as others in the series, contact us today.

CONTACT US



Terms of Use: The content and images within this presentation are for local educational purposes only and contain copyrighted material. VisualDx images and illustrations must remain within the context of this presentation and not be removed or repurposed in any way including social media, Internet, or other digital media. If you have any questions, feel free to contact us at images@visualdx.com. Our full **image use policy**, including prohibited uses, can be found [here](#).

© 2020 VisualDx*. All rights reserved.